



► Additional material is published online only. To view please visit the journal online (http://dx.doi.org/10.1136/ qutjnl-2015-310114).

¹Cancer Research UK
Cambridge Institute, University
of Cambridge, Cambridge, UK
²Department of Biochemistry,
University of Cambridge,
Cambridge, UK
³A.I.Virtanen Institute for
Molecular Sciences, University
of Eastern Finland, Kuopio,
Finland
⁴Department of Radiology,
University of Cambridge,
Cambridge, UK

Cambridge, UK
⁵Princess Margaret Cancer
Centre, Toronto, Ontario,
Canada
⁶Cold Spring Harbor

⁶Cold Spring Harbor Laboratory, New York, New York, USA

Correspondence to

Professor Kevin M Brindle, Department of Biochemistry, University of Cambridge, Tennis Court Road, Cambridge CB2 1GA, UK; kmb1001@cam.ac.uk

Received 4 June 2015 Revised 19 July 2015 Accepted 6 August 2015 Published Online First 7 September 2015

ORIGINAL ARTICLE

MRI with hyperpolarised [1-¹³C]pyruvate detects advanced pancreatic preneoplasia prior to invasive disease in a mouse model

Eva M Serrao, ^{1,2} Mikko I Kettunen, ^{1,2,3} Tiago B Rodrigues, ^{1,2} Piotr Dzien, ^{1,2} Alan J Wright, ^{1,2} Aarthi Gopinathan, ¹ Ferdia A Gallagher, ^{1,4} David Y Lewis, ^{1,2} Kristopher K Frese, ⁵ Jaime Almeida, ¹ William J Howat, ¹ David A Tuveson, ⁶ Kevin M Brindle ^{1,2}

ABSTRACT

Objectives Pancreatic cancer (PCa) is treatable by surgery when detected at an early stage. Non-invasive imaging methods able to detect both established tumours and their precursor lesions are needed to select patients for surgery. We investigated here whether pancreatic preneoplasia could be detected prior to the development of invasive cancers in genetically engineered mouse models of PCa using metabolic imaging.

Design The concentrations of alanine and lactate and the activities of lactate dehydrogenase (LDH) and alanine aminotransferase (ALT) were measured in extracts prepared from the pancreas of animals at different stages of disease progression; from pancreatitis, through tissue with predominantly low-grade and then high-grade pancreatic intraepithelial neoplasia and then tumour. ¹³C magnetic resonance spectroscopic imaging (¹³C-MRSI) was used to measure non-invasively changes in ¹³C labelling of alanine and lactate with disease progression, following injection of hyperpolarised [1-¹³C] pyruvate.

Results Progressive decreases in the alanine/lactate concentration ratio and ALT/LDH activity ratio with disease progression were accompanied by a corresponding decrease in the [1-¹³C]alanine/[1-¹³C] lactate signal ratio observed in ¹³C-MRSI images of the pancreas.

Conclusions Metabolic imaging with hyperpolarised [1-¹³C]pyruvate enables detection and monitoring of the progression of PCa precursor lesions. Translation of this MRI technique to the clinic has the potential to improve the management of patients at high risk of developing PCa.

INTRODUCTION

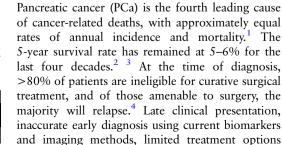

Significance of this study

What is already known on this subject?

- Pancreatic cancer is one of the leading causes of cancer-related deaths. If detected at an early stage, it is potentially curable.
- ► New diagnostic techniques are urgently required for the detection of early-stage pancreatic cancer.
- Application of dynamic nuclear polarisation has increased the sensitivity of magnetic resonance spectroscopy by more than 10 000-fold, allowing real-time imaging of tissue metabolism in vivo.
- ► Hyperpolarised [1-¹³C]pyruvate has been used recently in humans for the first time to detect tumours in the prostate.

What are the new findings?

- ▶ Progression of pancreatic cancer from tissue containing predominantly low-grade precursor lesions to tissue containing tumour showed a decreasing alanine/lactate concentration ratio and alanine aminotransferase (ALT)/lactate dehydrogenase (LDH) activity ratio in tissue extracts.
- ▶ ¹³C-magnetic resonance spectroscopic images of the pancreas following injection of hyperpolarised [1-¹³C]pyruvate showed a decrease in the [1-¹³C] alanine/[1-¹³C]lactate signal ratio with disease progression, which was explained by the changes in alanine and lactate concentrations and LDH and ALT activities.
- Metabolic imaging with hyperpolarised [1-13C] pyruvate can be used to detect and monitor the progression of pancreatic cancer precursor lesions in a mouse model of the human disease.

How might it impact on clinical practice in the foreseeable future?

▶ ¹³C-magnetic resonance spectroscopic imaging with hyperpolarised [1-¹³C]pyruvate may allow a non-invasive, radiation-free method for early detection of disease progression in individuals at high risk of developing pancreatic cancer, allowing curative intervention to be offered at an earlier stage and consequently improving patient survival and prognosis.



To cite: Serrao EM, Kettunen MI, Rodrigues TB, *et al. Gut* 2016;**65**: 465–475.



and drug resistance continue to make PCa difficult to treat.⁵ Since PCa is potentially curable by surgery, the best option to improve survival rates would be to increase the number of candidates for surgery through early detection of disease progression.

Pancreatic ductal adenocarcinoma (PDA) evolves through a spectrum of intraepithelial neoplasia (PanIN) precursor lesions as a result of accumulating mutations. PanIN1 and PanIN2 can occur in normal individuals and in chronic pancreatitis without ever evolving into PDA, whereas PanIN3, termed carcinoma in situ, shares many of the genetic alterations of PDA and has a greater potential to evolve into invasive PDA. 6-10 Between 10% and 36% of those diagnosed with PCa have a genetic predisposition, for example, individuals with familial pancreatic cancer (FPC), and selective screening of this population is recommended. 11-13 However, identification of curable precursor lesions of PDA in these individuals is still unsatisfactory. Non-invasive proton magnetic resonance spectroscopy (¹H-MRS) measurements of tissue metabolites have been limited by low sensitivity and masking of the lactate proton signal by intense overlapping lipid resonances, with the few studies that have been performed focusing on the differentiation of PCa from pancreatitis and normal tissue. 14 15 The only clinically available serum biomarker, CA19.9, is of limited use, crosssectional imaging techniques are unreliable and invasive endoscopic procedures are operator dependent and can give unclear and false-positive findings. 11 16 17 Thus, there is an urgent need for the development of new and better diagnostic methods. 11

¹³C magnetic resonance spectroscopic imaging (¹³C-MRSI) using ¹³C-labelled substrates, in which the ¹³C nuclear spins have been hyperpolarised using dynamic nuclear polarisation, has revolutionised metabolic imaging with MR by increasing the sensitivity of detection by >10 000-fold.¹⁸ This has allowed imaging of hyperpolarised ¹³C labelled substrates and the metabolites formed from them in vivo.¹⁹ Hyperpolarised [1-¹³C] pyruvate has been the most widely used substrate, having shown considerable promise in preclinical studies for tumour grading and assessment of treatment response.¹⁹ ²⁰

We show here, in genetically engineered mouse models that recapitulate many of the clinical, histopathological, genetic and metabolic aspects of the human disease, that hyperpolarised [1-¹³C]pyruvate has the potential to detect and follow the progression of pancreatic precursor lesions towards invasive PCa. ²¹⁻²⁴

MATERIALS AND METHODS

Animal preparation

Experiments complied with licences issued under the Animals (Scientific Procedures) Act of 1986. Protocols were approved by the Cancer Research UK, Cambridge Institute Animal Welfare and Ethical Review Body. LSL-Kras^{G12D/+}- p48^{Cre/+} (KC) mice (2, 4 and 9 months old) with mPanIN lesions, LSL-Kras^{G12/D+}; LSL-Tpr53^{R172H/+}; Pdx-1-Cre (KPC) mice (3–6 months old) with spontaneous PCa, LSL-Kras^{G12D/+} and p48^{Cre/+} control mice (age matched to KC mice), Pdx-1-Cre (PC) control mice (age matched to KPC) and C57BL/6 control wild-type (wt) mice, with no pancreatic lesions (6–8 weeks old) were used.²³ Tumours were studied at <5 mm diameter. Acute pancreatitis was induced in wt mice by six hourly intraperitoneal injections with 50 μg/kg of caerulein (Sigma-Aldrich, Dorset, UK).²⁵

Hyperpolarisation of [1-13C]pyruvate

[1-¹³C]Pyruvic acid samples (44 mg, 14 mol/L; 99% ¹³C) containing 15 mmol/L of trityl radical, tris (8-carboxy-2,2,6,6-tetra-

(hydroxyethyl)-benzo-[1,2-4,5]-bis-(1,3)-dithiole-4-yl)-methyl sodium salt (OX063; GE Healthcare, Amersham, UK) and 1.5 mmol/L of an aqueous solution of a gadolinium chelate (Dotarem, Guerbet, Roissy, France) were polarised in a Hypersense polariser (Oxford Instruments, Abingdon, UK). The frozen sample was dissolved at 180°C in 6 mL buffer containing 40 mM HEPES, 94 mM NaOH, 30 mM NaCl and 50 mg/L EDTA. Polarisation levels ranged from 16% to 25%, measured using a polarimeter (Oxford Instruments, UK).

Magnetic resonance spectroscopy and imaging

Mice were anaesthetised by inhalation of 1-2% isoflurane (Isoflo, Abbotts Laboratories, Maidenhead, UK) in air/O2 (75/25% vol/vol, 2 L/min). Body temperature was maintained using warm air. Breathing rate (~80 bpm) and body temperature (37°C) were monitored (Biotrig, Small Animal Instruments, Stony Brook, New York, USA). Experiments were performed in a 7.0-T horizontal bore magnet (Agilent, Palo Alto, California, USA) using an actively decoupled dual-tuned ¹³C/¹H volume transmit coil (Rapid Biomedical, Rimpar, Germany) and a 20 mm diameter 13C receiver coil (Rapid Biomedical). The pancreas was localised using respiratory-gated coronal and axial T₂-weighted fast spin-echo images (repetition time (TR) 2 s; echo time (TE) 12 ms; field of view (FOV) 80 mm×40 mm; data matrix 512×256; slice thickness 1.25 mm; 12 slices). Hyperpolarised [1-13C]pyruvate (0.3 mL, 82 mM) was injected intravenously, via a tail vein catheter, over a period of 3 s, and the animal placed inside the magnet. Axial ¹³C chemical-shift images (CSI) (TR 30 ms; TE 1.5 ms; FOV 40×40 mm; data matrix 32×32 with centre-out encoding order; spectral width 6 kHz; total acquisition time 30 s, flip angle 5°) were collected from the 4-8-mm-thick slices selected from the ¹H images. Spectroscopic image acquisition commenced 20±2 s after the start of injection, with a total time between dissolution and data acquisition of ~30 s. CSI analysis was performed in MATLAB (The Mathworks, Massachusetts, USA), by an independent blinded observer. The data were multiplied by a cosine function and zero-filled to 128 points in both spatial directions, linebroadened to 20 Hz and zero-filled to 1024 points in the spectral dimension before Fourier transformation, phase and baseline correction and peak integration. A total of 139 spectroscopic imaging examinations were performed in 93 mice. From these, 10 scans were excluded due to poor visualisation of the pancreas (n=3), poor signal-to-noise ratio in the 13 C spectra (n=5) and death of the mouse following injection (n=2).

Measurements of enzyme activities and metabolite concentrations

Mice were sacrificed by cervical dislocation and pancreatic tissue rapidly excised and freeze-clamped using liquid nitrogen-cooled tongs. Tissues were homogenised in radioimmunoprecipitation assay buffer (50 mM HEPES, 1 mM EDTA, 0.7% sodium deoxycholate, 1% Nonidet P-40, 0.5 M lithium chloride, pH 7.6), using a Precellys 24 homogeniser (Stretton Scientific, Stretton, UK). Homogenates were centrifuged and lactate dehydrogenase (LDH) and alanine aminotransferase (ALT) (Abcam, Ref. ab105134, Cambridge, UK) activities in the supernatant were assayed spectrophotometrically.²⁶ Lactate and alanine concentrations were determined using ¹H NMR spectroscopy. Tissues were extracted using a methanol:chloroform:water protocol, and high-resolution ¹H and ¹H-decoupled ¹³C NMR spectra were obtained at 14.1 T (25°C, pH 7.2) using a Bruker 600 MHz NMR spectrometer (Bruker, Ettlingen, Germany).²⁷ The acquisition conditions were ¹H, 90° pulses; 7.3 kHz spectral width; 4.5 s acquisition time; 32k data points; 64 transients; and 12.5 s recycling time; ¹³C, 30° pulses; 36.0 kHz spectral width; 0.9 s acquisition time; 32k data points; 2048 transients; and 14 s recycling time. Proton chemical shifts were referenced to 5 mM 3-(trimethylsilyl)-2,2′,3,3′-tetradeuteropropionic acid (TSP; 0.0 ppm), which was added to the samples. Peak integrals were analysed using ACD/SpecManager (ACD/Labs, Bracknell, UK). Data were zero-filled twice and multiplied by an exponential function prior to Fourier transformation. All ¹H NMR resonance areas were normalised relative to the TSP resonance.

¹H NMR measurements of ¹³C label exchange in pancreatic tissue extracts

Freeze-clamped pancreatic tissue was homogenised (1:2; g/mL) using a Precellys 24 homogeniser (Stretton Scientific, Stretton, UK) in a buffer designed to simulate the intracellular conditions. This contained 40 mM HEPES (pH 7.1) 10 mM nicotinamide, 2 mM dithiothreitol, 0.2 mM glutamate, 0.1 mM pyridoxal phosphate, 0.4 mM NAD⁺ and 0.2 M KCl at 37°C. Unlabelled alanine and lactate were added at concentrations equivalent to those measured in the respective tissues (table 1). ¹³C label incorporation from [3-13C]pyruvate into alanine and lactate was measured using ¹H NMR from the splitting of their respective methyl proton resonances due to ¹H-¹³C coupling. Measurements were made using a one-dimensional ¹H-NOESY sequence with continuous-wave solvent saturation of 3.7 s in a total TR of 5.0 s with a mixing time of 0.15 s, 12.51 ppm spectral width and 8192 complex points. The sample temperature was maintained at 37°C. Spectra were analysed in MATLAB (The Mathworks) and used to calculate the concentrations of unlabelled and 3-13C labelled pyruvate, alanine and lactate at each time point. Rates of isotope exchange between pyruvate and alanine and lactate were calculated by fitting a linear function to the initial five points of the 3-13C alanine or lactate concentration curves. These rate constants, corrected for the effect of dilution of the tissue extract (wet weight (g) of homogenised tissue) in the NMR tube sample volume (mL), were used to calculate the extent of isotope exchange that would have been observed in vivo at 20 s after injection of hyperpolarised [1-13C]pyruvate.

PET/CT

Clinical images were acquired 89 min after intravenous injection of 356 MBq of ¹⁸F-labelled fluorodeoxyglucose (¹⁸F-FDG). Mice were fasted overnight prior to intravenous administration of 5 MBq of ¹⁸F-FDG (IBA Molecular, Guildford, UK). Data were acquired between 60 and 90 min in list-mode format on a NanoPET/CT scanner (Mediso, Hungary). A CT image was acquired for anatomic registration. PET images were reconstructed using a two-dimensional ordered-subset expectation maximisation method using five iterations and six subsets. Images were normalised and corrected for decay, dead-time and random events producing an image with 283 mm isotropic voxels. The image was visualised using Vivoquant 1.23 software (InviCRO, Massachusetts, USA).

Autoradiography

Autoradiography was performed following intravenous injection of 10 MBq $^{18}\text{F-FDG}$ 90 min prior to culling. The pancreas was removed and snap-frozen in isopentane at -70°C before cryosectioning (10 μm) at -18°C . Sections were thaw mounted, dried and apposed overnight to a storage phosphor screen before imaging on a Typhoon Trio (GE Healthcare) at 25 μm resolution. Sections were then processed with H&E using standard methods.

Quantitative PCR

Pancreatic tissue samples were placed in a RNA later solution (QIAGEN, Manchester, UK), stored for at least 24 h at 4°C and then snap-frozen until processed. Total RNA was isolated using the QIAGEN Tissue Lyser and QIAGEN RNeasy kits. cDNA was synthesised from 1 μ g of RNA using a QPCR cDNA Synthesis Kit (Applied Biosystems, Paisley, UK) and analysed by quantitative real-time PCR on a 7900 HT real-time PCR system using relative quantification ($\Delta\Delta$ Ct) with the Taqman gene expression assays (Applied Biosystems). FAM-labelled assays are listed in online supplementary methods.

Histology and immunohistochemistry

Sections of formalin-fixed paraffin-embedded tissue were stained with H&E, anti-carbonic anhydrase IX (CAIX) rabbit polyclonal antibody (1:250 dilution) (Santa Cruz, sc-25600, Texas, USA) and with anti-CD31 (1:50 dilution) rat monoclonal antibody (BD Biosciences, Ref. 553370, Oxford, UK). For quantification of mPanIN, pancreata were sectioned at 100 µm intervals and individual mPanIN lesions were counted (figure 1). PanIN lesions were classified as low grade (sum of mPanIN 1 and 1A) and high grade (sum of mPanIN 2 and 3), as described previously. The Aperio Microvessel Analysis V.1 algorithm was used to analyse CD31 staining (Leica Biosystems, Milton Keynes, UK) and tuned to report longitudinal and transverse cut vessels with a minimum vessel area threshold of 50 µm.

Statistical analysis and quantification

Results are expressed as mean±SEM, unless stated otherwise. Statistical significance was tested using Prism V.6 (GraphPad Software, San Diego, USA) with one-way analysis of variance (ANOVA) (Tukey's post hoc test) or Kruskal–Wallis test when ANOVA assumptions were not met (Dunn's post hoc test).

RESULTS

Glucose uptake in the mouse model and in humans

We used KPC mice that carry K-ras and p53 mutations, leading to early onset of PDA, and KC mice, which have only the K-ras mutation and which show slower progressing lesions and develop PDA later in life.^{21 22} As in high-risk individuals, the disease burden in the KC mice increased with time (figure 1), with mice at 2 months having mainly normal tissue (~60%) and low-grade mPanIN (~40%), at 4 months mainly low-grade mPanIN and at 9 months equal amounts of low-grade and high-grade mPanIN. Acute pancreatitis was induced in wt mice by intraperitoneal injections of caerulein.²⁵ Images and tissue extracts for metabolite and enzymatic analysis were acquired from the whole pancreas, and therefore, reflected the increasing disease burden as the animals aged.

As in the human disease, PDA in these mice showed high levels of ¹⁸FDG uptake in PET images, reflecting increased glucose uptake and phosphorylation (figure 2). Autoradiography of excised pancreas sections showed that increased FDG uptake was confined to regions containing mPanIN lesions and PDA (figure 2). A recent study using an inducible Kras^{G12D} model of PDA demonstrated loss of FDG uptake and a decrease in glucose uptake and lactate secretion following loss of Kras^{G12D} expression.²⁸ This study also showed a decrease in expression of the glucose transporter GLUT1 and in the hexokinases HK1 and HK2. Consistent with this previous study, we observed increased expression of the glucose transporters GLUT1 and GLUT3 and the hexokinases HK1 and HK2 in PDA compared with normal tissue (figure 2).

Lactate and alanine concentrations and lactate dehydrogenase and alanine aminotransferase activities in tissue extracts

, 3						
Tissue	Alanine concentration (μmol/g of wet tissue)	Lactate concentration (µmol/g of wet tissue)	Lactate dehydrogenase activity (mU/mg of protein) (n=3)	Alanine aminotransferase activity (mU/mg of protein) (n=3)		
Control pancreas (n=19)	1.82±0.32	1.55±0.24	204.35±53.1	6.10±0.35		
Induced pancreatitis (n=12)	1.19±0.2	1.36±0.20	300.78±93.0	9.09±1.25		
4-month-old pancreas (n=20)	0.98±0.11	1.80±0.20	616.44±100.05†(*)	5.09±1.32		
9-month-old pancreas (n=16)	1.08±0.30	4.24±1.21	763.46±106.40†(**) ‡(*)	3.94±0.23		
Tumour (sarcomatoid) (n=13)	4.58±1.00§(*) ¶(**)	17.80±4.1 §(***) †(****) ‡(****)	1008.9±49.25§(*) †(****) ‡(***)	0.28±0.01		
Tumour (PDA) (n=12)	1.70±0.37	8.14±1.67 §(**) †(***) ‡(**)	1142.44±19.55 §(**) ¶(*) †(****) ‡(****)	0.17±0.04‡(*)		

Pancreatic tissues from controls (LSL-Kras^{G12D/+} (n=4); p48^{Cre} (n=4); p4x-1-Cre (PC) (n=6) and C57BL/6 wild-type (n=5)), 4-month-old and 9-month-old KC mice bearing mPanIN lesions and KPC mice with tumours. Mean±SEM.

Changes in alanine and lactate concentrations and LDH and ALT activities with disease progression

The alanine/lactate concentration ratio, measured in tissue extracts, showed a significant decrease with disease progression (figures 3 and 4A), due primarily to an increase in lactate concentration, which was consistent with the increased FDG uptake in mPanIN and PDA lesions (figure 2) and indicates an increase in glycolytic flux (table 1). There was also a progressive increase in LDH activity (EC 1.1.1.27) (table 1). Decreases in glucose uptake, lactate production and LDHA expression have been reported previously following loss of Kras G12/D expression in a similar mouse model of the disease.²⁸ There were no significant changes in the mean vascular density with disease progression (see online supplementary figure S1A), indicating that these metabolic changes are unlikely to be

explained by changes in tissue perfusion. We also observed very similar metabolic profiles in sarcomatoid and PDA tumours (see figure 4), which have different morphology, with sarcomatoid tumours being well-vascularised and stromal deficient. ²⁹ There was, however, higher expression of CAIX in high-grade lesions (see online supplementary figure S1B-D).³⁰ There were no significant differences in the concentration ratio in the various mouse strains that do not develop disease (see online supplementary figure S2 and table 2) nor in the activity of LDH (table 2). There were also no significant differences in the alanine/lactate concentration ratios between the PDA tumours that developed in KC mice and those that developed in KPC mice (see online supplementary figure S2), demonstrating that the metabolic differences could not be attributed to strain differences.

Figure 1 Histological progression of mPanIN in p48Cre;LSL-Kras^{G12D} mice. Percentage of normal (including % of reactive ducts) and neoplastic ducts in low-grade (sum of mPanIN 1 and 1A) and high-grade (sum of mPanIN 2 and 3) lesions in mice with an average age of 2 (n=6), 4 (n=4) and 9 months (n=6). Mean±SEM; *p<0.05, **p<0.01, ***p<0.001. n, number of animals; PanIN, pancreatic intraepithelial neoplasia.

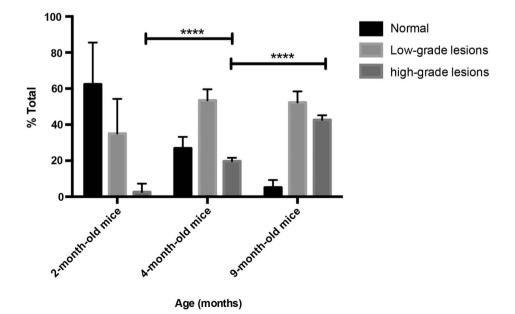

^{*}p<0.05, **p<0.01, ***p<0.001, ****p<0.001.

[†]Significantly different compared with control pancreas.

[‡]Significantly different compared with induced pancreatitis.

[§]Significantly different compared with 4-month-old pancreas

Significantly different from 9-month-old pancreas.

KC, LSL-Kras^{612D/+}- p48^{Cre/+}; KPC, LSL-Kras^{G12/D+};LSL-Tpr53^{R172H/+};Pdx-1-Cre; n, number of animals; PanIN, pancreatic intraepithelial neoplasia; PDA, pancreatic ductal adenocarcinoma.

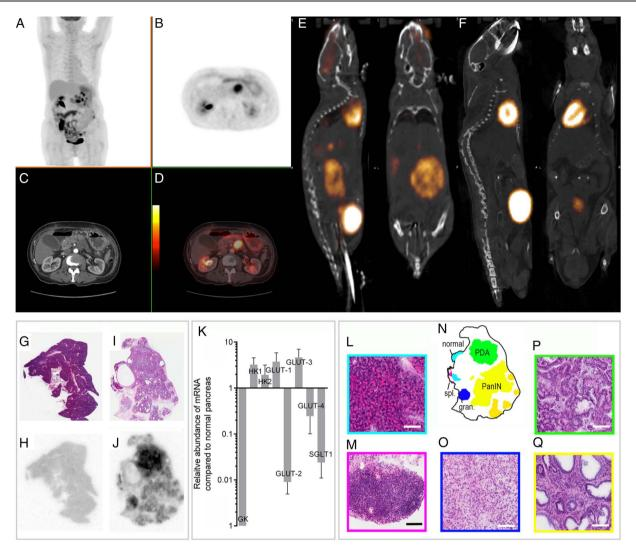

Figure 2 PET-CT images of pancreatic cancer in a human and in a LSL-Kras^{G12/D+};LSL-Tpr53^{R172H/+};Pdx-1-Cre (KPC) mouse and autoradiographic analysis of ¹⁸F-fluorodeoxyglucose (FDG) uptake in a 9-month-old control (wild-type (wt) mouse, and in a 13-month-old LSL-Kras^{G12D/+} - p48^{Cre/+} (KC) mouse with mPanIN lesions and a pancreatic ductal adenocarcinoma (PDA) tumour and changes in hexokinase and glucose transporter expression in PDA-containing pancreas compared with normal pancreas. Clinical images of a 70-year-old woman with metastatic adenocarcinoma of the body of the pancreas and biopsy proven peritoneal and liver metastases. Coronal maximum intensity projection image (A) and axial (B) ¹⁸F-FDG-PET images acquired with time-of-flight imaging at the level of the pancreas showing tracer uptake in the pancreatic tumour with a maximum standardised uptake value (SUVmax) of 15.4. Axial contrast-enhanced CT (C) and fused PET-CT images (D) with the PET images shown as a false-colour scale superimposed over the grey-scale CT images. Representative ¹⁸F-FDG PET-CT images from a KPC mouse (E) with histologically confirmed pancreatic ductal adenocarcinoma and a *wt* mouse (F). H&E staining of a representative normal pancreas (G) with corresponding ¹⁸F-FDG autoradiography (H). H&E staining of a diseased pancreas from a KC mouse (I) and corresponding ¹⁸F-FDG autoradiography (J). The signal intensities in (H) and (J) are comparable. Areas of distinct histopathology corresponding to the tissue sections in (I) and (J) are shown in (N). At high (20×) magnification, normal pancreatic tissue (L), splenic lymphoid tissue (spl.) (M), granuloma tissue (gran.) (O), pancreatic ductal adenocarcinoma (P) and mouse pancreatic intraepithelial neoplasia ¹⁴ are shown. Horizontal bars represent 100 μm. Overexpression of GLUT-1, GLUT-3, hexokinase 1, hexokinase 2 and underexpression of glucokinase, GLUT-2, GLUT-4 and SGLT1 in PDA-containing pancreas (n=5) compared with normal pancreas (n=4), measured by quantitative real-tim

Imaging disease progression with hyperpolarised [1-¹³C] pyruvate

¹³C CSI were acquired 20±2 s after intravenous injection of hyperpolarised [1-¹³C]pyruvate from an axial 4–8-mm-thick slice through the pancreas. Slice location was determined from high-resolution T₂-weighted ¹H images (figure 5). We observed signals from [1-¹³C]pyruvate, and from [1-¹³C]lactate and [1-¹³C]alanine, which are formed by exchange of the hyperpolarised ¹³C label between the injected pyruvate and the endogenous lactate and alanine pools, respectively (figure 6). ³¹ ³² The [1-¹³C]alanine/[1-¹³C]lactate signal ratio, which had a coefficient of variation of 20.9% (see online

supplementary table S1), showed the same decrease with disease progression as the alanine/lactate concentration ratio (figure 4B). With both measurements, tumour-bearing mice and 9-month-old KC mice, which had a significant amount of high-grade mPanIN (figure 1), could be distinguished from 4-month-old KC mice and from control wt mice and wt mice with induced pancreatitis. The capability of the technique to distinguish between low-grade mPanIN and high-grade mPanIN and tumour became even clearer when 2-month-old KC mice were imaged as models of low-grade PanIN (figure 4B) as these animals have very low levels of high-grade mPanIN (figure 1).²¹ Similar but less marked trends were observed with

Figure 3 ¹³C and ¹H MR spectra acquired at different stages of disease progression. The predominant lesion present is indicated in the tissue sections obtained post mortem. The ¹H spectra were acquired from pancreatic tissue extracts and the ¹³C spectra were acquired in vivo following injection of hyperpolarised [1-¹³C] pyruvate. In each condition, alanine and lactate resonances are plotted on the same scale, normalised to the alanine integral in the ¹H spectra and to the pyruvate peak in the ¹³C spectra. Ala, alanine; Lac, lactate; Pyr, pyruvate; Pyr H, pyruvate hydrate.

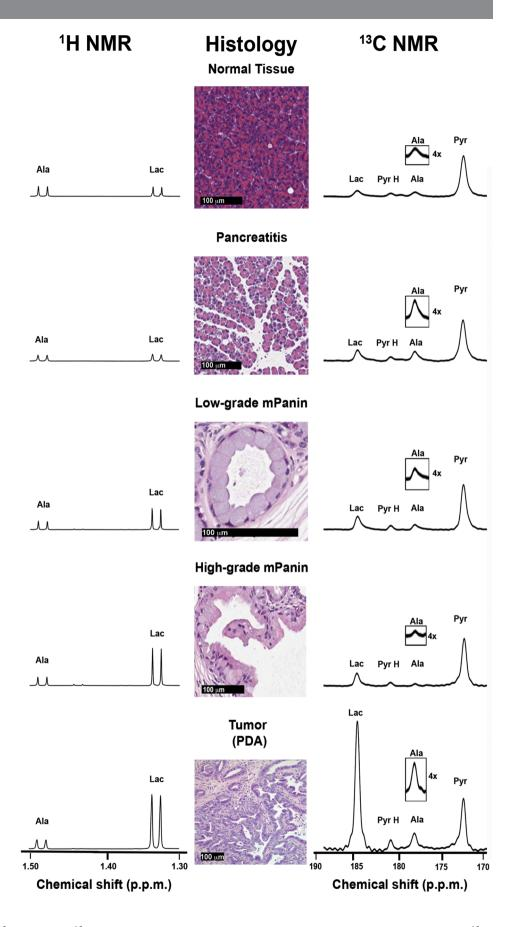

disease progression in the [1-¹³C]alanine/[1-¹³C]pyruvate and [1-¹³C]lactate/[1-¹³C]pyruvate signal ratios (see online supplementary figure S3). The corresponding inverse trends

were observed in the lactate/alanine concentration and [1-¹³C] lactate/[1-¹³C]alanine signal ratios (see online supplementary figure S3). There were no significant differences in the

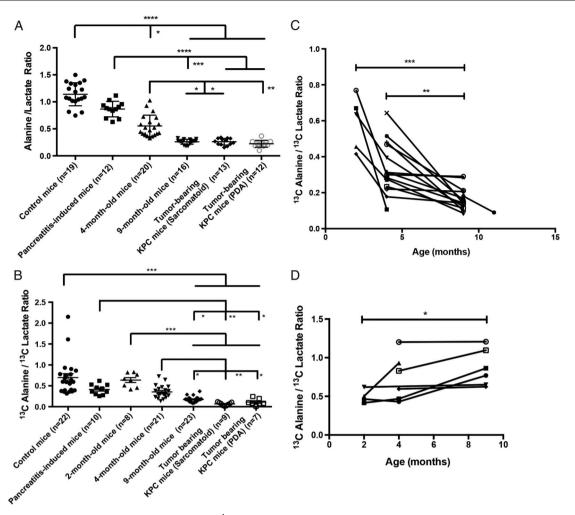

Figure 4 Alanine/lactate concentration ratios measured by ¹H NMR in pancreatic tissue extracts (A) and the corresponding hyperpolarised [1-¹³C] alanine/[1-¹³C]lactate signal ratios observed in ¹³C chemical shift images of the pancreas (B) of control mice between 2 and 9 months; KC mice at 2, 4 and 9 months and tumour-bearing KPC mice. Changes in the [1-¹³C]alanine/[1-¹³C]lactate signal ratios in individual KC (n=16) (C) and control mice (n=7) (D) at the indicated ages. Mean±SEM. *p<0.05, **p<0.01, ***p<0.001, ****p<0.0001. n, number of animals. PDA, pancreatic ductal adenocarcinoma.

hyperpolarised [1-¹³C]alanine/[1-¹³C]lactate signal ratios in those strains that do not develop disease (see online supplementary figure S2).

In order to determine whether disease progression could be followed in the same individual, we imaged KC mice (n=16), and a cohort of control littermates (n=7), at 2, 4 and 9 months of age. Disease progression was confirmed in another group of KC mice (n=16) where pancreas histology was assessed by an

independent blinded observer (figure 1). The higher percentage of high-grade lesions found in the 4-month-old and 9-month-old KC mice, compared with that observed previously, may be explained by the different promoter (p48) used here to drive Cre recombinase expression. Imaging of these animals, following injection of hyperpolarised [1-¹³C]pyruvate, showed that there was a 44% and a 71% decrease in the [1-¹³C]alanine/[1-¹³C]lactate signal ratio between 2-month-old and 4-month-old

Table 2 Lactate and alanine concentrations and lactate dehydrogenase activities measured in the pancreas of the different mouse strains used in this study that do not develop disease

Tissues	Alanine (µmol/g of wet tissue)	Lactate (µmol/g of wet tissue)	Lactate dehydrogenase activity (mU/mg of protein) (n=3)
Wt (C57BL/6) (n=5)	3.81±0.46† (*)	3.00±0.31† (*)	204.35±53.10
p48 ^{Cre/+} (n=4)	1.30±0.42	1.07±0.34	369.6±80.2
LSL-Kras ^{G12D/+} (n=4)	1.16±0.28	1.12±0.26	229.88±20.50
Pdx-1-Cre (PC) (n=6)	0.93±0.06	0.95±0.13	222.54±55.93

Mean±SEM.

^{*}p<0.05

[†]Significantly higher compared with PC. n, number of animals; wt, wild-type.

Pancreas

Figure 5 Identification and anatomical location of the pancreas in a wild-type (*wt*) mouse (A), a 9-month-old LSL-Kras^{G12D/+}- p48^{Cre/+} (KC) mouse (B), a LSL-Kras^{G12/D+}; LSL-Tpr53^{R172H/+};Pdx-1-Cre (KPC) mouse with a pancreatic ductal adenocarcinoma tumour (C) and a 4-month-old KC mouse (D), in axial (A and C) and coronal (B and D) T₂-weighted ¹H images and at necropsy. Necropsy of the wt mouse (E) from which the image shown in (A) was acquired and the corresponding necropsy (F) and histology (G) of the 4-month-old KC mouse from which the image shown in (D) was acquired. Consistent attachment of the pancreas to the spleen was identified by MRI and at necropsy. The pancreas, or tumour in the case of (C), are demarcated by a white line. Open arrows indicate normal and diseased pancreas and tumour; white filled arrows indicate spleen; white circles indicate liver; black arrows indicate areas of normal pancreas and black circles indicate examples of areas of low-grade mPanIN.

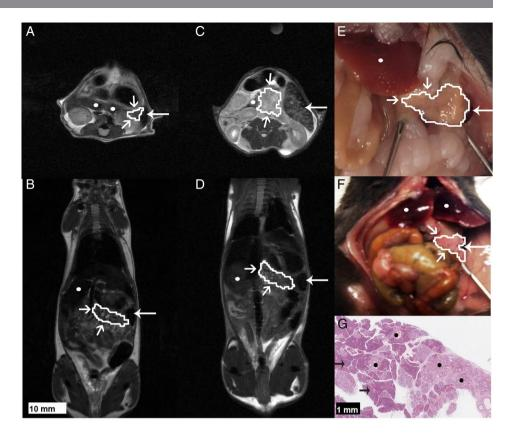

and 9-month-old mice, respectively, as well as a 50% decrease between 4-month-old and 9-month-old KC mice (figure 4C), which was consistent with the measurements on groups of animals (figure 4B). Control littermates (LSL-Kras^{G12D/+}; p48^{Cre}; Pdx-1-Cre (PC) and C57BL/6 wt) showed either no change in the ratio or an increase (figure 4D).

Measurements of ¹³C labelling in pancreas extracts

Imaging of lactate and alanine labelling in the pancreas in vivo was validated by measuring ¹³C labelling of alanine and lactate in rapidly excised and freeze-clamped pancreas and by measuring label exchange in cell-free pancreas homogenates. Partitioning of ¹³C label between injected, non-hyperpolarised,

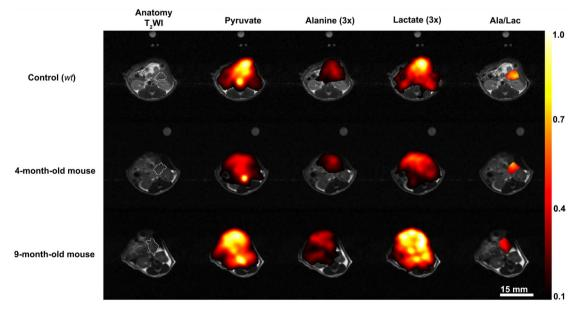

Figure 6 Representative ¹³C spectroscopic images showing the spatial distribution of labelled pyruvate, lactate and alanine in control (wild-type (wt)), 4-month-old and 9-month-old LSL-Kras^{G12D/+}- p48^{Cre/+} (KC) mice. The lactate, alanine and the alanine/lactate ratio are displayed as voxel intensities relative to the maximal pyruvate signal. In the case of alanine and lactate, these have been increased by a factor of 3 to aid visualisation. The [1-¹³C]alanine/[1-¹³C]lactate signal ratio is shown for a region of interest that encompasses the pancreas. The location of the pancreas was identified in the T₂-weighted ¹H images, which are shown in grey scale. The pancreas is outlined in white on the anatomical image. A fiducial marker was included to serve as a reference. The colour scales represent arbitrary linearly distributed intensities for the hyperpolarised images.

Table 3 Partition of ¹³C label between alanine and lactate following incubation of [3-¹³C]pyruvate with pancreatic tissue homogenates and in pancreatic tissues in vivo following intravenous injection of [3-¹³C]pyruvate

	Concentrations of	added metabolites	. 12	¹³ C-alanine/ ¹³ C-lactate ratio in vivo
Pancreatic tissue type	Alanine (mM)	Lactate (mM)	[3- ¹³ C]alanine/[3- ¹³ C]lactate ratio in pancreatic homogenates	(20 s after intravenous injection of [3- ¹³ C]pyruvate)
Control	2	2	3.34	2.28
Induced pancreatitis	1	1	1.33	0.56
4-month-old mice	1	2	0.85	0.62
9-month-old mice	1	4	0.11	0.17
Tumour (PDA)	2	9	0.04	0.09

Partitioning of the ¹³C label between alanine and lactate was measured in pancreatic tissue homogenates using dynamic ¹H NMR measurements and by ¹³C NMR in pancreatic tissue that was rapidly excised 20 s after intravenous injection of 0.3 mL of 82 mM [3-¹³C]pyruvate.

PDA. pancreatic ductal adenocarcinoma.

[3-¹³C]pyruvate, and endogenous alanine and lactate was reproduced in cell-free pancreatic tissue extracts, where the decrease in the [3-¹³C]-labelled alanine/lactate signal ratio with disease progression was similar to that measured in freeze-clamped tissue extracts prepared 20 s after intravenous injection of [3-¹³C]pyruvate (table 3) and similar also to the hyperpolarised [1-¹³C]alanine/[1-¹³C]lactate ratio measured in vivo in 9-month-old KC and tumour-bearing mice (figure 4B). The lower ratio observed in vivo for normal tissue, pancreatitis and, to a lesser extent, for 4-month-old mice may reflect partial volume effects, where tissue outside the pancreas was imaged.

DISCUSSION

We have shown that imaging exchange of hyperpolarised ¹³C label between injected [1-13C]pyruvate and the endogenous alanine and lactate pools can be used to detect and follow the progression of pancreatic precursor lesions, differentiating normal pancreas, pancreatitis and tissue with predominantly low-grade mPanIN from tissue with predominantly high-grade mPanIN and tumour. This distinction is the most important clinically since patients with high-grade lesions or early-stage PCa could be offered potentially curative surgery. 11 Differentiation was most clear for KC mice at 2 months of age, where there was largely normal tissue and low-grade mPanIN present (figure 1), in which was no overlap of the hyperpolarised [1-13Clalanine/ [1-13C]lactate signal ratios with the ratios observed in 9-month-old and tumour-bearing animals (figure 4B). However, although we could distinguish in these inbred mouse strains pancreas with predominantly low-grade mPanIN from tissue with predominantly high-grade mPanIN and tumour, it is unlikely that these thresholds for the ¹³C-labelled alanine/lactate ratio would be preserved or indeed consistent in an outbred human population. Instead, we envisage that the technique would be used in human individuals at high risk of developing PCa to look for evidence of the presence of disease and subsequently to monitor disease progression. The feasibility of such an approach was demonstrated by following disease progression in individual animals (figure 4C).

The decrease in the [1-¹³C]alanine/[1-¹³C]lactate signal ratio can be explained by increases in lactate concentration (figure 3) and LDH activity and a decrease in ALT activity (EC 2.6.1.2) (table 1).¹⁹ ³¹ Alanine concentration also affects ¹³C hyperpolarised label exchange between [1-¹³C]pyruvate and alanine (see online supplementary table S2); however, the alanine concentrations were largely unchanged (table 1). Increased LDH activity has been reported in human PCa and decreases in glucose uptake and lactate production and in GLUT1, HK1,

HK2 and LDHA expression have been reported previously following loss of Kras^{G12/D} expression in a similar mouse model of PCa.²⁸ ³³ Although we observed an increase in CAIX expression, which is regulated by HIF1α, HIF1α is not thought to play a significant role in glycolytic enzyme expression in this model of PCa.²⁸ ³⁰ Instead, the MAPK pathway and Myc-directed transcription are thought to play key roles.²⁸ Similar patterns of lactate and alanine labelling, following injection of hyperpolarised [1-¹³C]pyruvate, have been observed previously in prostate tumours, where increased lactate labelling was observed with increasing histological grade and in a c-Myc-driven liver cancer model, where higher alanine labelling was observed in pre-cancerous lesions and higher lactate labelling in the resulting tumours.²⁰ ³⁴

Several promising molecular imaging probes for detection of PanIN lesions have been described, including Claudin-4 and cathepsin-activatable near-infrared probes and a single-photon emission CT (SPECT) probe, based on Plectin-1, which detected primary pancreatic tumours and metastatic foci in orthotopic mouse models of PDA. 35-37 The 13C-MRSI experiment described here, however, has several potential advantages. In contrast to imaging with NIR probes, which may be limited by a requirement to use invasive and operator-dependent procedures, such as endoscopy or laparotomy, the technique could be used to produce non-invasive three-dimensional metabolic maps of the pancreas, at depth, which should allow more ready detection of diseased areas. Unlike imaging with PET or SPECT probes, the technique does not use ionising radiation and therefore could be used to screen and follow-up high-risk patients over a prolonged period of time.³⁷ Recent observations suggest that at least 10 years are needed for the initiating mutation to evolve into invasive carcinoma within the high-grade PanIN lesion and an additional 5-6 years are required before cancer cells acquire metastatic capability.³⁸ The technique may also offer opportunities for ultrasound (US)-guided targeted endoscopic biopsies using fused US-MRSI images.

A limitation of the current study was the extent of disease in the mouse model, where in 9-month-old KC mice high-grade mPanIN occupied ~40% of the pancreas. However, the human pancreas is considerably larger, measuring approximately 12–20 cm×2 cm×2 cm as compared to ~1.8 cm×~5 mm (craniocaudal axis)×~3 mm (anteroposterior axis) in the mouse, and in individuals with FPC PanIN lesions consist of small, generally <5 mm, intraductal lesions, which in high-risk individuals are focally distributed at a rate of 1.51 lesions/cm². ^{39–43} Since the voxel size used in the first clinical study in prostate cancer was 7×7×7 mm³, which it may be possible to improve on with

Pancreas

higher levels of polarisation, then we believe that both the image resolution and the disease burden should be sufficient to detect disease progression in the clinic. 44 45 The main factor limiting translation to the clinic is the short half-life of the hyperpolarised 13C label. Nevertheless, initial results from the first clinical trial have shown this to be sufficient to probe lesions in the prostate. 44

The absolute signal intensities from pyruvate, alanine and lactate are dependent on a number of factors, including the degree of polarisation of the injected pyruvate, transit time, amount of pyruvate delivered to the tissue and the variable rate of loss of polarisation in all three species. However, by measuring the ratio of the signal in alanine and lactate, which depends mainly on the relative activities of LDH and ALT and the alanine and lactate pool sizes, these factors are largely corrected for.

In summary, improved diagnostic tools for screening and follow-up of individuals at high risk of developing PCa represent a clear and unmet clinical need. 11-13 We have shown here that imaging exchange of hyperpolarised 13 C label between injected [1-13 C]pyruvate and the endogenous alanine and lactate pools, in well-established and realistic mouse models of the disease, can be used to non-invasively detect and follow progression of pancreatic preneoplastic lesions. The technique may provide an improved diagnostic and screening tool for individuals at high risk of developing PCa, enabling not only a better risk stratification but also earlier curative intervention with potential improvements in overall prognosis and patient survival. However, the true potential of the technique can only be established in clinical studies on patients with PCa and on individuals at risk of developing the disease.

Contributors EMS conceived. EMS and KMB designed the study. EMS, MIK, AJW, TBR, AG, PD, KKF, DYL, JA and FAG performed experiments. EMS, MIK, AJW, FAG, PD, TBR, DYL, KKF and WJH analysed data. EMS and KMB wrote and MIK and DAT edited the paper.

Funding The work was supported by a Cancer Research UK Programme grant (17242) to KMB and the CRUK-EPSRC Imaging Centre in Cambridge and Manchester (16465). EMS is a recipient of a fellowship from the European Union Seventh Framework Programme (FP7/2007-2013) under the Marie Curie Initial Training Network METAFLUX (project number 264780). TBR is a recipient of an Intra-European Marie Curie (FP7-PEOPLE-2009-IEF, Imaging Lymphoma) fellowship and a Long-term European Molecular Biology Organization (EMBO-ALT-1145-2009) fellowship. EMS and JA acknowledge the educational support of Programme for Advanced Medical Education from Calouste Gulbenkian Foundation, Champalimaud Foundation, Ministerio de Saude and Fundacao para a Ciencia e Tecnologia, Portugal. The polariser and related materials were provided by GE Healthcare. The polarimeter was provided by NIHR Cambridge Biomedical Centre. The laboratory is a member of and receives support from the Cancer Research UK & Engineering and Physical Science Research Council Cancer Imaging Center in Cambridge and Manchester. The authors would also like to acknowledge Dr Judit Espana, Dr Athena Matakidou, Dr Madhu Basetti, Dr Jose Sandoval and Sarah McGuire for their help with experiments as well as the Tumor Models Core of Cancer Research UK-Cambridge Institute.

Competing interests This work was conducted under a research agreement with GE Healthcare. KMB, MIK and PD hold patents with GEH on some aspects of the polariser technology.

Provenance and peer review Not commissioned; externally peer reviewed.

Open Access This is an Open Access article distributed in accordance with the terms of the Creative Commons Attribution (CC BY 4.0) license, which permits others to distribute, remix, adapt and build upon this work, for commercial use, provided the original work is properly cited. See: http://creativecommons.org/licenses/by/4.0/

REFERENCES

- 1 Siegel R, Ward E, Brawley O, et al. Cancer statistics, 2011: the impact of eliminating socioeconomic and racial disparities on premature cancer deaths. CA Cancer J Clin 2011;61:212–36.
- Siegel R, Naishadham D, Jemal A. Cancer statistics, 2013. CA Cancer J Clin 2013;63:11–30.

- 3 Ahlgren JD. Epidemiology and risk factors in pancreatic cancer. Semin Oncol 1996;23:241–50.
- Wray CJ, Ahmad SA, Matthews JB, et al. Surgery for pancreatic cancer: recent controversies and current practice. Gastroenterology 2005;128:1626–41.
- 5 Chari ST. Detecting early pancreatic cancer: problems and prospects. Semin Oncol 2007:34:284–94.
- 6 Hermanova M, Nenutil R, Kren L, et al. Proliferative activity in pancreatic intraepithelial neoplasias of chronic pancreatitis resection specimens: detection of a high-risk lesion. Neoplasma 2004;51:400–4.
- 7 Hruban RH, Adsay NV, Albores-Saavedra J, et al Pancreatic intraepithelial neoplasia: a new nomenclature and classification system for pancreatic duct lesions. Am J Surg Pathol 2001;25:579–86.
- 8 Maitra A, Fukushima N, Takaori K, et al. Precursors to invasive pancreatic cancer. Adv Anat Pathol 2005;12:81–91.
- 9 Volkholz H, Stolte M, Becker V. Epithelial dysplasias in chronic pancreatitis. Virchows Arch 1982;396:331–49.
- 10 Feldmann G, Maitra A. Molecular genetics of pancreatic ductal adenocarcinomas and recent implications for translational efforts. J Mol Diagn 2008;10:111–22.
- 11 Canto MI, Harinck F, Hruban RH, et al. International Cancer of the Pancreas Screening (CAPS) Consortium summit on the management of patients with increased risk for familial pancreatic cancer. Gut 2013;62:339–47.
- 12 Lichtenstein P, Holm NV, Verkasalo PK, et al. Environmental and heritable factors in the causation of cancer—analyses of cohorts of twins from Sweden, Denmark, and Finland. N Engl J Med 2000;343:78–85.
- 13 Lynch HT, Smyrk T, Kern SE, et al. Familial pancreatic cancer: a review. Semin Oncol 1996:23:251–75
- 14 Fang F, He X, Deng H, et al. Discrimination of metabolic profiles of pancreatic cancer from chronic pancreatitis by high-resolution magic angle spinning ¹H nuclear magnetic resonance and principal components analysis. Cancer Sci 2007;98:1678–82.
- 15 Cho SG, Lee DH, Lee KY, et al. Differentiation of chronic focal pancreatitis from pancreatic carcinoma by in vivo proton magnetic resonance spectroscopy. J Comput Assist Tomogr 2005;29:163–9.
- 16 Goggins M. Identifying molecular markers for the early detection of pancreatic neoplasia. Semin Oncol 2007;34:303–10.
- 17 Canto MI, Goggins M, Yeo CJ, et al. Screening for pancreatic neoplasia in high-risk individuals: an EUS-based approach. Clin Gastroenterol Hepatol 2004;2:606–21.
- 18 Ardenkjaer-Larsen JH, Fridlund B, Gram A, et al. Increase in signal-to-noise ratio of >10,000 times in liquid-state NMR. Proc Natl Acad Sci USA 2003;100:10158–63.
- 19 Day SE, Kettunen Mİ, Gallagher FA, et al. Detecting tumor response to treatment using hyperpolarized ¹³C magnetic resonance imaging and spectroscopy. Nat Med 2007:13:1382–7
- 20 Albers MJ, Bok R, Chen AP, et al. Hyperpolarized ¹³C lactate, pyruvate, and alanine: noninvasive biomarkers for prostate cancer detection and grading. Cancer Res 2008;68:8607–15.
- 21 Hingorani SR, Petricoin EF, Maitra A, et al. Preinvasive and invasive ductal pancreatic cancer and its early detection in the mouse. Cancer Cell 2003;4:437–50.
- Hingorani SR, Wang L, Multani AS, et al. Trp53R172H and KrasG12D cooperate to promote chromosomal instability and widely metastatic pancreatic ductal adenocarcinoma in mice. Cancer Cell 2005;7:469–83.
- 23 Olive KP, Jacobetz MA, Davidson CJ, et al. Inhibition of Hedgehog signaling enhances delivery of chemotherapy in a mouse model of pancreatic cancer. Science 2009;324:1457–61.
- 24 Fendrich V, Schneider R, Maitra A, et al. Detection of precursor lesions of pancreatic adenocarcinoma in PET-CT in a genetically engineered mouse model of pancreatic cancer¹. Neoplasia 2011;13:180–6.
- Algul H, Treiber M, Lesina M, et al. Pancreas-specific RelA/p65 truncation increases susceptibility of acini to inflammation-associated cell death following cerulein pancreatitis. J Clin Invest 2007;117:1490–501.
- Vassault A. Lactate dehydrogenase. UV-method with pyruvate and NADH. In: H. U. Bergmeyer, ed. Methods of enzymatic analysis 1983;3:118–26.
- 27 Wu H, Southam AD, Hines A, et al. High-throughput tissue extraction protocol for NMR- and MS-based metabolomics. Anal Biochem 2008;372:204–12.
- Ying H, Kimmelman AC, Lyssiotis CA, et al. Oncogenic Kras maintains pancreatic tumors through regulation of anabolic glucose metabolism. Cell 2012;149:656–70.
- Olson P, Chu GC, Perry SR, et al. Imaging guided trials of the angiogenesis inhibitor sunitinib in mouse models predict efficacy in pancreatic neuroendocrine but not ductal carcinoma. Proc Natl Acad Sci USA 2011;108:E1275–84.
- 30 Kaluz S, Kaluzova M, Liao SY, et al. Transcriptional control of the tumor- and hypoxia-marker carbonic anhydrase 9: a one transcription factor (HIF-1) show? Biochim Biophys Acta 2009;1795:162–72.
- 31 Witney TH, Kettunen MI, Brindle KM. Kinetic modeling of hyperpolarized ¹³C label exchange between pyruvate and lactate in tumor cells. *J Biol Chem* 2011;286:24572–80.
- 32 Harrison C, Yang C, Jindal A, et al. Comparison of kinetic models for analysis of pyruvate-to-lactate exchange by hyperpolarized ¹³ C NMR. NMR Biomed 2012;25:1286–94.
- Goldman RD, Kaplan NO, Hall TC. Lactic dehydrogenase in human neoplastic tissues. Cancer Res 1964;24:389–99.

Pancreas

- 34 Hu S, Balakrishnan A, Bok RA, et al. ¹³C-pyruvate imaging reveals alterations in glycolysis that precede c-Myc-induced tumor formation and regression. *Cell Metab* 2011;14:131–42.
- 35 Eser S, Messer M, Eser P, et al. In vivo diagnosis of murine pancreatic intraepithelial neoplasia and early-stage pancreatic cancer by molecular imaging. Proc Natl Acad Sci USA 2011;108:9945–50.
- 36 Neesse A, Hahnenkamp A, Griesmann H, et al. Claudin-4-targeted optical imaging detects pancreatic cancer and its precursor lesions. Gut 2013;62:1034–43.
- 37 Bausch D, Thomas S, Mino-Kenudson M, et al. Plectin-1 as a novel biomarker for pancreatic cancer. Clin Cancer Res 2011;17:302–9.
- 38 Yachida S, Jones S, Bozic I, *et al.* Distant metastasis occurs late during the genetic evolution of pancreatic cancer. *Nature* 2010;467:1114–17.
- 39 Konstantinidis IT, Vinuela EF, Tang LH, et al. Incidentally discovered pancreatic intraepithelial neoplasia: what is its clinical significance? Ann Surg Oncol 2013;20:3643–7.

- 40 Sakorafas GH, Tsiotos GG, Korkolis D, et al. Individuals at high-risk for pancreatic cancer development: management options and the role of surgery. Surg Oncol 2012;21:e49–58.
- 41 Shi C, Klein AP, Goggins M, *et al.* Increased prevalence of precursor lesions in familial pancreatic cancer patients. *Clin Cancer Res* 2009;15:7737–43.
- 42 Hruban RH, Pitman MB, Klimstra DS. Tumors of the pancreas. AFIP atlas of tumor pathology. Washington, DC: American Registry of Pathology/Armed Forces Institute of Pathology, 2007.
- 43 de Graaff CS, Taylor KJ, Simonds BD, et al. Gray-scale echography of the pancreas. Re-evaluation of normal size. Radiology 1978;129:157–61.
- 44 Nelson SJ, Kurhanewicz J, Vigneron DB, et al. Metabolic imaging of patients with prostate cancer using hyperpolarized [1-13C]pyruvate. Sci Transl Med 2013;5: 198ra08.
- 45 Johannesson H, Macholl S, Ardenkjaer-Larsen JH. Dynamic Nuclear Polarization of [1-13C]pyruvic acid at 4.6 tesla. J Magn Reson 2009;197:167–75.



MRI with hyperpolarised [1-¹³C]pyruvate detects advanced pancreatic preneoplasia prior to invasive disease in a mouse model

Eva M Serrao, Mikko I Kettunen, Tiago B Rodrigues, Piotr Dzien, Alan J Wright, Aarthi Gopinathan, Ferdia A Gallagher, David Y Lewis, Kristopher K Frese, Jaime Almeida, William J Howat, David A Tuveson and Kevin M Brindle

Gut 2016 65: 465-475 originally published online September 7, 2015 doi: 10.1136/gutinl-2015-310114

Updated information and services can be found at: http://gut.bmj.com/content/65/3/465

These include:

Supplementary Material

Supplementary material can be found at:

http://gut.bmj.com/content/suppl/2015/09/07/gutjnl-2015-310114.DC1.

html

This article cites 44 articles, 11 of which you can access for free at: References

http://gut.bmj.com/content/65/3/465#BIBL

This is an Open Access article distributed in accordance with the terms of Open Access

the Creative Commons Attribution (CC BY 4.0) license, which permits others to distribute, remix, adapt and build upon this work, for commercial use, provided the original work is properly cited. See:

http://creativecommons.org/licenses/by/4.0/

Email alerting service

Receive free email alerts when new articles cite this article. Sign up in the

box at the top right corner of the online article.

Topic Collections

Articles on similar topics can be found in the following collections

Open access (264) Pancreas and biliary tract (1931) Pancreatic cancer (648) Pancreatitis (530)

Notes

To request permissions go to: http://group.bmj.com/group/rights-licensing/permissions

To order reprints go to: http://journals.bmj.com/cgi/reprintform

To subscribe to BMJ go to: http://group.bmj.com/subscribe/